Rogério Ribeiro de Paiva<sup>(a)</sup> Paulo Tadeu de Souza Figueiredo<sup>(b)</sup> André Ferreira Leite<sup>(b)</sup> Maria Alves Garcia Silva<sup>(c)</sup> Eliete Neves Silva Guerra<sup>(d)</sup>

- (a) Department of Oral Radiology, School of Dentistry, University Center of Anapolis (UniEvangélica), Anápolis, GO, Brazil.
- (b) Department of Oral Radiology, Department of Dentistry, School of Health Sciences, University of Brasília, Brasília, DF, Brazil.
- <sup>(e)</sup>Department of Stomatological Sciences, Federal University of Goiás, Goiânia, GO, Brazil.
- (d) Department of Oral Pathology, Department of Dentistry, School of Health Sciences, University of Brasília, Brasília, DF, Brazil.

**Declaration of Interests:** The authors certify that they have no commercial or associative interest that represents a conflict of interest in connection with the manuscript.

Corresponding Author: Rogério Ribeiro de Paiva E-mail: rogeriopaiva@cultura.com.br

Received for publication on Jun 18, 2011 Accepted for publication on Sep 30, 2011

# Oral cancer staging established by magnetic resonance imaging

Abstract: The aim of this study was to compare clinical staging and magnetic resonance imaging (MRI) staging for oral cancer, and to assess inter-observer agreement between oral and medical radiologists. A total of 10 patients diagnosed with oral cancer were assessed before treatment. A head and neck surgeon performed clinical TNM staging. Two medical radiologists and two oral radiologists performed a new staging assessment by interpreting MRI scans, without prior knowledge of the clinical staging. They evaluated the extent of the primary tumor (T), metastasis to regional lymph nodes (N) and grouping by stages. The data were analyzed using the Kappa Index. There was significant agreement (p < 0.05) between the clinical and MRI staging assessments made by one oral radiologist for N stage, and between those made by one medical radiologist for the T and N stages and for the grouping by stages. In the MRI assessment, there was significant agreement among all four observers for both T stage and grouping by stages. For the N stage, there was no significant agreement between one oral radiologist and one medical radiologist or between both medical radiologists. There was significant agreement among the remaining radiologists. There was no agreement between the clinical and MRI staging. These results indicate the importance of using MRI for the diagnosis of oral cancer. Training initiatives and calibration of medical and oral radiologists should be promoted to provide an improved multidisciplinary approach to oral cancer.

**Descriptors:** Magnetic Resonance Imaging; Mouth Neoplasms; Head and Neck Neoplasms.

## Introduction

The prognosis of carcinoma of the maxillofacial region is influenced by a variety of factors, such as the degree of cellular differentiation, size, location, presence of infiltration into the bone tissue, immune response, age, gender, patient's socio-economic status and the presence of cervical lymph node metastasis, the latter being considered the most significant factor when determining the prognosis.<sup>1-3</sup> Incidence and mortality rates vary from one country to another and even within countries, because of differences in customs, especially tobacco use and alcohol consumption, environmental factors and the quality of medical care.<sup>4</sup> Oral cancer is diagnosed after clinical examination, biopsy and anatomic pathology examination of the lesion have been carried out. After the diagnosis has been established, an assessment is then needed of the extent and spread of the disease. Staging, which can be defined as the quantification of the clinical parameters of the disease, helps in making therapeutic decisions and in establishing a prognosis for the patient.<sup>1-3,5,6</sup> The TNM system classifies the anatomical extent of the disease in any part of the body, by using clinical observation and histological and surgical complementation, or diagnostic imaging methods.

The choice of appropriate treatment for patients with oral cancer depends largely on accurate pretreatment staging and, above all, on the detection of cervical lymph node involvement.<sup>2,3,7</sup> In cases of clinically negative necks (N0), the clinical examination may present up to a 40% failure rate in detecting lymph node metastases.<sup>2,3,8,9</sup> A combination of clinical and imaging examinations is essential for detecting metastatic lymph nodes and establishing the prognosis.<sup>10,11</sup> Of the imaging modalities, computed tomography (CT) and magnetic resonance imaging (MRI) seem to be the most appropriate for the pre-therapeutic staging of head and neck tumors, because they provide information on the extent of the lesion, infiltration of large vessels and metastases in lymph nodes.<sup>3,12-14</sup>

The major advantage of MRI is that it provides excellent soft tissue detail visualization and does not involve any biological risks for the patient. Research that can facilitate or provide further information on staging means that patients will be adequately treated and consequently have a greater chance of being cured. The aim of this study was to compare the staging (TNM classification) established by clinical and MRI examinations for oral cancer, and to assess inter-observer agreement between medical and oral radiologists when analyzing MRI scans.

# Methodology Sample

A total of 10 patients seen at the Oral Cancer Center at the Division of Dentistry in the University Hospital of Brasília (UnB), from October 2005 to December 2008, with a histologically proven diagnosis of oral squamous cell carcinoma were examined and submitted to MRI before treatment. This study was approved by the Ethics Committee at UnB (no. 025/2007) and informed consent was obtained from all patients. Table 1 presents the clinical characteristics of the patients.

After clinical examination and biopsies, the patients were referred to a head and neck surgeon to establish their clinical TNM stage and undergo treatment. They concomitantly underwent the CT and MRI examinations. The CT data were published in a previous study.<sup>15</sup> Four observers interpreted the MRI scans. Observers 1 and 2 were dental specialists holding a Master's in oral radiology, and Observers 3 and 4 were medical radiologists. These four radiologists established staging based on the MRI scans without any prior knowledge of the clinical staging already established by the head and

e study	Case	Gender	Age	Tobacco use	Alcohol consumption	Primary site – Side	Clinical TNM	Grouping
ample.	1	Female	50	No	No	Gum – R	T2N0M0	Ш
	2	Male	72	Yes	Yes	Base of tongue – L	T3N0M0	
	3	Male	55	Yes	Yes	Retromolar region – L	T2N1M0	
	4	Male	51	Yes	Yes	Floor of mouth – R/L	T4N2M0	IVA
	5	Male	41	Yes	Yes	Tongue – R/L	T4N2M0	IVA
	6	Male	69	Yes	Yes	Floor of mouth – R/L	T4N0M0	IVA
	7	Female	48	Yes	Yes	Side of tongue – R	T1N0M0	I
	8	Female	50	Yes	No	Base of tongue – R	T1N0M0	I
	9	Male	62	Yes	Yes	Side of tongue – R	T1N0M0	I
	10	Male	54	Yes	Yes	Floor of mouth – R	T2N2M0	IVA

 Table 1 - Demographic and

 clinical data of patients in the study

 sample

R = right; L = left.

neck surgeon.

Three parameters were evaluated, namely, the extent of the primary tumor (T), the presence/absence and extent of metastasis in regional lymph nodes (N) and the grouping by stages. The criteria established by Prehn *et al.*<sup>16</sup> were used to ascertain which cervical lymph nodes were affected when cervical metastasis occurred.

## Magnetic resonance imaging and interpretation

MRI was performed with a Signa Excite 1.5 high-field device (1.5 Tesla) (General Electric Healthcare Inc., Milwaukee, USA), following the protocol of the institution. Images of the head and neck region were taken to assess cervical lymph node involvement. The examinations included  $T_1$  (TR/TE, 350/13.1 ms; FOV 24 × 24 mm; slice width/gap, 3,5/1 mm; slice number, 30),  $T_1$  with contrast (TR/TE, 300/4.8 ms; FOV 24 × 24 mm; slice width/gap, 3,5/1 mm; slice number, 30) and  $T_2$ -weighted (TR/TE, 4600/99.4 ms; FOV 26 × 26 mm; slice width/gap, 5/1 mm; slice number, 30) sequences on three anatomical planes (axial, coronal and sagittal). A gadolinium-based contrast agent (Gd/DTPA - Diethylene Triamine Pentaacetic Acid) was used.

The MRI scans were interpreted on a Toshiba Satellite A65 laptop computer (Toshiba America Information Systems, Inc., Irvine, USA), with a 14inch screen. Printed films were not used. The eFilm 2.0 program (Merge Healthcare Inc., Chicago, USA), which provides a DICOM (Digital Imaging Communication in Medicine) reading, was used to visualize and analyze the images. The MR images were considered the standard parameter in this study.

#### Statistical analysis

A descriptive analysis was performed using mean, median, standard deviation, and both maximum and minimum values. The SPSS for Windows program, version 13.0 (SPSS Inc., Chicago, USA) was used for all the statistical tests. Inter-observer agreement as regards MRI staging, T stage, N stage and grouping by stages was analyzed using Cohen's kappa index. A statistical significance level of 95% (p value < 0.05) and a 5% error level were considered for the analyses. Interpretation criteria of the kappa index recommended by Landis and Koch<sup>17</sup> were used to analyze the results.

## Results

Table 2 shows that agreement for the T stage was excellent (k = 0.85) between Observers 1 and 2 (oral radiologists) and moderate (k = 0.47) between Observers 3 and 4 (medical radiologists).

All four observers presented different results for the T stage using the clinical and MRI examinations. The highest rate of agreement (k = 0.46 = moderate) was presented by Observer 4.

Table 3 shows that agreement for the N stage was substantial (k = 0.69) between Observers 1 and 2 (oral radiologists) and considerable (k = 0.38) between Observers 3 and 4 (medical radiologists).

All four observers presented different results for the N Stage using the clinical and MRI examinations.

Table 4 shows that the agreement for grouping by

Table 2 - Inter-observer and
clinical and MRI examination
agreement for T Stage.

		Obs. 1	Obs. 2	Obs. 3	Obs. 4
	Clinical T	k = 0.29 (p = 0.116)	k = 0.31 (p = 0.100)	k = 0.17 (p = 0.366)	k = 0.46 (p = 0.012)*
	Obs. 1		K= 0.85 (p < 0.000)*	k = 0.42 (p = 0.024)*	k = 0.58 (p = 0.001)*
-	Obs. 2			k = 0.57 (p = 0.003)*	k = 0.73 (p < 0.000)*
-	Obs. 3				k = 0.47 (p = 0.006)*

k = kappa value; \*p < 0.05 = statistically significant agreement; Obs. = observer; 1 and 2 = oral radiologists; 3 and 4 = medical radiologists.

Table 3 - Inter-observer and           clinical and MRI examination		Obs. 1	Obs. 2	Obs. 3	Obs. 4
agreement for N Stage.	Clinical N	k = 0.35 (p = 0.115)	k = 0.69 (p = 0.003)*	k = 0.47 (p = 0.056)	k = 0.69 (p = 0.001)*
	Obs. 1		k = 0.69 (p = 0.003)*	k = 0.84 (p < 0.000)*	k = 0.24 (p = 0.274)
	Obs. 2			k = 0.84 (p < 0.000)*	k = 0.55 (p = 0.014)*
	Obs. 3				k = 0.38 (p = 0.075)

k=kappa value; \*p <0.05 = statistically significant agreement; Obs. = observer; 1 and 2 = oral radiologists; 3 and 4 = medical radiologists.

 
 Table 4 - Inter-observer and clinical and MRI examination agreement for Group Staging.

nd on		Obs. 1	Obs. 2	Obs. 3	Obs. 4
g.	Clinical Grouping	k = 0.31 (p = 0.100)	k = 0.31 (p = 0.100)	k = 0.13 (p = 0.509)	k = 0.44 (p = 0.022)*
	Obs. 1		k = 0.72 (p < 0.000)*	k = 0.72 (p < 0.000)*	k = 0.44 (p = 0.017)*
_	Obs. 2			K = 0.58 (p = 0.001)*	K = 0.72 (p < 0.000)*
	Obs. 3				K = 0.44 (p = 0.014)*

k=kappa value; \*p < 0.05 = statistically significant agreement; Obs. = observer; 1 and 2 = oral radiologists; 3 and 4 = medical radiologists.

stages was substantial (k = 0.72) between Observers 1 and 2 (oral radiologists) and moderate (k = 0.44) between Observers 3 and 4 (medical radiologists).

All four observers presented different results for the grouping by stages using the clinical and MRI examinations. The highest rate of agreement (k = 0.44 = moderate) was presented by Observer 4.

Table 5 shows that there was significant agreement (p < 0.05) between the clinical and MRI staging assessments made by one oral radiologist (Observer 2) for N stage, and significant agreement between those made by one medical radiologist (Observer 4) for T and N stages and for grouping by stages.

As to MRI staging, there was significant agreement (p < 0.05) among all four observers for T stage and for grouping by stages, and there was no significant agreement between Observers 1 and 4, or between 3 and 4, for N stage. In all other comparisons, there was significant agreement (p < 0.05) for N stage (Table 6).

## Discussion

The results of the present study contribute to recognizing the importance of MRI examination in establishing the staging of oral cancer.

Carcinoma lesions in the oral cavity are very aggressive and usually infiltrate the surrounding tissue and lymph vessels, producing metastasis in the cervical region.<sup>2,18</sup>

CT and MRI examinations are the most significant methods of diagnostic imaging in the preoperative staging of head and neck tumors, because they provide information on the extent of the lesion, infiltration of large vessels and lymph node metastasis, thereby facilitating treatment planning and prognosis.<sup>12-14,19</sup> During the preoperative phase of a patient's squamous cell carcinoma, CT scans are essential for evaluating the primary lesion and the possibility of bone invasion, and especially for defining involvement in cervical lymph node chains.<sup>12-14,19</sup> In the preoperative treatment of oral cancer, it has been shown that MRI is better for evaluating soft tissue, bone marrow involvement and perineural invasion,

Table 5 - Agreement between           clinical and MRI staging	Agreement between clinical and MRI staging	T stage	N stage	Grouping
assessments for all four observers.	clinical × oral radiologist (Obs. 1)	k = 0.29	k = 0.35	k = 0.31
	clinical × oral radiologist (Obs. 2)	k = 0.31	k = 0.68*	k = 0.31
	clinical × medical radiologist (Obs. 3)	k = 0.17	k = 0.47	k = 0.13
	clinical × medical radiologist (Obs. 4)	k = 0.46*	k = 0.69*	k = 0.44*

k = kappa value; \*p < 0.05 = statistically significant agreement; Obs. = observer.

Table 6 -	Inter-observer
agreement fo	or MRI staging.

Inter-observer agreement	T stage	N stage	Grouping
oral radiologist 1 × oral radiologist 2	k = 0.85*	k = 0.69*	k = 0.72*
oral radiologist 1 × medical radiologist 3	$k = 0.42^*$	k = 0.84*	k = 0.72*
oral radiologist 1 × medical radiologist 4	k = 0.58*	k = 0.24	k = 0.44*
oral radiologist 2 × medical radiologist 3	k = 0.57*	k = 0.84*	k = 0.58*
oral radiologist 2 × medical radiologist 4	k = 0.73*	k = 0.55*	k = 0.72*
medical radiologist $3 \times$ medical radiologist $4$	k = 0.47*	k = 0.38	k = 0.44*

k = kappa value; \*p < 0.05 = statistically significant agreement.

and has been particularly decisive in the diagnosis of small lesions.<sup>7,20,21</sup>

The discrepancies found in the comparisons between the staging established by clinical and MRI examinations demonstrate the importance of this study. A clinical staging assessment lower than the real staging could result in ineffective treatment and/ or increase the possibility of recurrence in a particular case, whereas a higher clinical staging assessment could lead to more radical treatment, thereby increasing treatment aftereffects. The related literature states that appropriate staging of a lesion is essential for decision-making during surgical and/or radiotherapy planning, for predicting the prognosis and for deciding how to carry out patient follow-up to guarantee greater life expectancy and cure.<sup>1,2,7</sup>

Different results were found between the clinical and MRI examinations for T staging. If a clinical staging assessment establishes a primary tumor as smaller than it really is, this could result in ineffective surgical margins and in an incomplete removal of the lesion.<sup>7</sup> Figures 1 through 3 show case number 8 clinically staged as T1, in which the MRI shows the primary tumor measuring 3.4 cm (T2). Surgical and anatomic pathology confirmation would be necessary to determine the actual size of the primary tumor.

Agreement among all four observers was sig-

nificant for MRI T staging. This agreement shows that MR images provide greater interpretation standardization. Calibration of the observers may have been decisive in achieving the agreement levels and should be used in joint training programs that prepare medical and oral radiologists to diagnose oral cancer at reference centers providing multidisciplinary care.<sup>15</sup>

There was substantial and significant agreement between the clinical and MRI staging performed by Observers 2 and 4 for N stage. Nevertheless, case number 3, clinically staged as N1, was staged as N0 by two observers (1 and 3) in the MRI examination. A higher clinical staging assessment, establishing a false-positive for regional metastasis, may lead to more radical treatment and increase morbidity. According to Malard *et al.*<sup>10</sup> and Scully and Bagan,<sup>11</sup> a combination of both clinical and imaging examinations is essential for the detection of metastatic cervical lymph nodes, and could improve staging and prognosis determination.

Agreement between Observers 1 and 2, 1 and 3, 2 and 3, and 2 and 4 in the MRI staging was significant, indicating that the pre-established criteria and image interpretation guide could also have been crucial for the level of agreement achieved for the N stage.

Different results were observed for the clinical

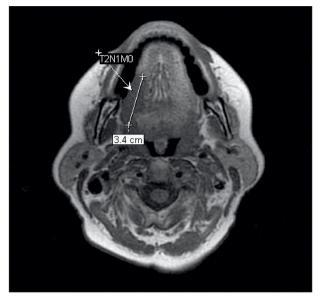

**Figure 1** - MRI axial slice,  $T_1$ -weighted, without contrast, showing a tumor of isosignal intensity at the base of the tongue (arrowhead), on the right side, measuring approximately 3.4 cm.

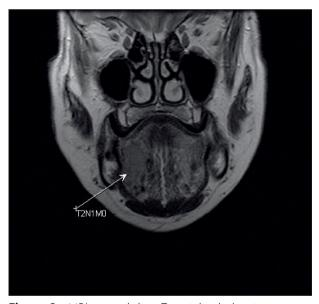

**Figure 3** - MRI coronal slice,  $T_2$ -weighted, showing a tumor of isosignal intensity at the base of the tongue (arrowhead), on the right side.

and MRI staging, and agreement was significant only for Observer 4. Among these results, three cases were staged as belonging to the IVA grouping, which represents lesions which are larger and at a more advanced stage, thereby facilitating diagnosis.<sup>15</sup> This confirms the greater importance of the MRI exami-

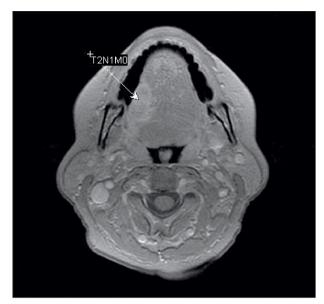

**Figure 2** - MRI axial slice,  $T_1$ -weighted, with contrast, showing a tumor of hyper-signal intensity (enhanced with contrast) at the base of the tongue (arrowhead), on the right side.

nation for smaller lesions. The definition of grouping by stages is critical in determining the patient's treatment plan, prognosis and survival span.

Agreement among all four observers for stage grouping using MRI was significant, and greater between the oral radiologists. Based on these results and on literature data, it could be stated that clinical examination, anatomic pathology testing and diagnostic imaging modalities (which could include CT and MRI) are necessary to establish the staging of patients with oral cancer. According to Weber et al.13 and Scully and Bagan,22 CT and MRI examinations seem to be the most important diagnostic tools when establishing pre-therapeutic staging of head and neck tumors. CT is essential, insofar as it provides a better evaluation of cervical lymph node involvement and invasion of bone cortices adjacent to the primary tumor area. The MRI examination provides a better evaluation of the soft tissues affected by the lesion and allows a more thorough evaluation of small tumors. This examination should be part of the treatment protocol of patients with oral cancer, depending on its availability, accessibility and the possibility of carrying out the examination. According to Warnakulasuriya,4 improvement in the quality of healthcare helps to reduce mortality rates.

While the results would indicate the importance of using MRI in the diagnosis of oral cancer, there is also a very obvious need for a combination of research and surgical and pathological information to identify sources of error in pretreatment staging. Joint training initiatives and calibration of medical and oral radiologists should be promoted to provide an improved multidisciplinary approach to oral cancer.

## References

- 1. Shah JP, Gil Z. Current concepts in management of oral cancer - Surgery. Oral Oncol. 2009 Apr-May;45(4-5):394-401.
- Gil Z, Carlson DL, Boyle JO, Kraus DH, Shah JP, Shaha AR, *et al.* Lymph node density is a significant predictor of outcome in patients with oral cancer. Cancer. 2009 Dec 15;115(24):5700-10.
- Liao CT, Lee LY, Huang SF, Chen IH, Kang CJ, Lin CY, *et al.* Outcome analysis of patients with oral cavity cancer and extracapsular spread in neck lymph nodes. Int J Radiat Oncol Biol Phys. 2010 Oct 7:1-8.doi:10.1016/j.ijrobp.2010.07.1998.
- 4. Warnakulasuriya S. Global epidemiology of oral and oropharyngeal cancer. Oral Oncol. 2009 Apr-May;45(4-5):309-16.
- Gospodarowicz MK, Miller D, Groone PA, Greene FL, Logan PA, Sobin LH. The process for continuous improvement of the TNM classification. Cancer. 2004 Jan;100(1):1-5.
- Patel SG, Shah JP. TNM Staging of cancers of the head and neck: striving for uniformity among diversity. CA Cancer J Clin. 2005 Jul-Aug;55(4):242-58.
- 7. Park JO, Jung SL, Joo YH, Jung CK, Cho KJ, Kim MS. Diagnostic accuracy of magnetic resonance imaging (MRI) in the assessment of tumor invasion depth in oral/oropharyngeal cancer. Oral Oncol. 2011 May;47(5):381-6.
- Carvalho AL, Kowalski LP, Borges JA, Aguiar S, Magrin J. Ipsilateral neck cancer recurrences after elective supraomohyoid neck dissection. Arch Otolaryngol Head Neck Surg. 2000 Mar;126(3):410-2.
- Freire AR, Lima EN, Almeida OP, Kowalski LP. Computed tomography and lymphoscintigraphy to identify lymph node metastases and lymphatic drainage pathways in oral and oropharyngeal squamous cell carcinomas. Eur Arch Otorhinolaryngol. 2003 Mar;260(3):148-52.
- Malard O, Toquet C, Jegoux F, Bordure P, Beauvillain de Montreuil C, Gayet-Delacroix, M. Computed tomography in TN stage evaluation of oral cavity and oropharyngeal cancers. Clin Imaging. 2004 Sep-Oct;28(5):360-7.
- Scully C, Bagan JV. Recent advances in Oral Oncology. Oral Oncol. 2007 Feb;43(2):107-15.
- 12. Lell M, Baum U, Greess H, Nömayr A, Nkenke E, Koester, M, *et al*. Head and neck tumors: imaging recurrent tumor and

# Conclusion

There was no agreement between the staging established by clinical and MRI examinations for oral cancer. MRI examination is useful to provide a better assessment of TNM staging, and the examinations should be analyzed by different professionals (physicians and dentists) in a multidisciplinary approach.

post-therapeutic changes with CT and MRI. Eur J Radiol. 2000 Mar;33(3):239-47.

- Weber A, Romo L, Hashmi S. Malignant tumors of the oral cavity and oropharynx: clinical, pathologic and radiologic evaluation. Neuroimaging Clin N Am. 2003 Aug;13(3):443-64.
- Albuquerque MA, Kuruoshi ME, Oliveira IR, Cavalcanti MG. CT assessment of the correlation between clinical examination and bone involvement in oral malignant tumors. Braz Oral Res. 2009 Apr-Jun;23(2):196-202.
- 15. Figueiredo PT, Leite AF, Freitas AC, Nascimento LA, Cavalcanti MG, Melo NS, *et al.* Comparison between computed tomography and clinical evaluation in tumour/node stage and follow-up of oral cavity and oropharyngeal cancer. Dentomaxillofac Radiol. 2010 Mar;39(3):140-8.
- Prehn R, Pasic T, Harari P, Brown W, Ford C. Influence of computed tomography on pretherapeutic tumor staging in head and neck cancer patients. Otolaryngol Head Neck Surg. 1998 Dec;19(6):628-33.
- 17. Landis JR, Koch GG. The measurement of observer agreement for categorical data. Biometrics. 1977 Mar;33(1):159-74.
- Walker DM, Boey G, Mcdonald LA. The pathology of oral cancer. Pathology. 2003 Oct;35(5):376-83.
- Vidiri A, Guerrisi A, Pellini R, Manciocco V, Covello R, Mattioni O, *et al.* Multi-detector row computed tomography (MDCT) and magnetic resonance imaging (MRI) in the evaluation of the mandibular invasion by squamous cell carcinomas (SCC) of the oral cavity. Correlation with pathological data. J Exp Clin Cancer Res. 2010 Jun 17;29:73. doi: 10.1186/1756-9966-29-73.
- Lenz M, Greess H, Baum U, Dobritz M, Kersting-Sommerhoff B. Oropharynx, oral cavity, floor of the mouth: CT and MRI. Eur J Radiol. 2000 Mar;33(3):203-15.
- Rumboldt Z, Day TA, Michel M. Imaging of oral cavity cancer. Oral Oncology. 2006 Oct;42(9):854-65.
- Scully C, Bagan JV. Oral squamous cell carcinoma: overview of current understanding of aetiopathogenesis and clinical implications. Oral Dis. 2009 Sep;15(6):388-99.